Base

TFAST® Echo Views - Rogue Version



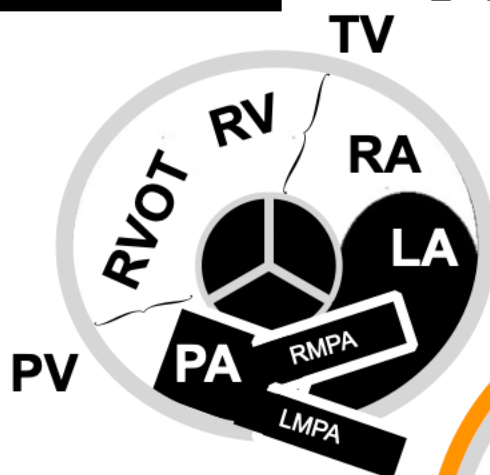

Normal - LA:Ao at Mercedes Benz View
*Dog and *Cat < 1.6 :1
*Obvious Abnormal LA:Ao $\geq 2:1$

Left Heart Non-echo Fallback Vet BLUE®
Dry All Views Rules Out
Left-sided Congestive Heart Failure



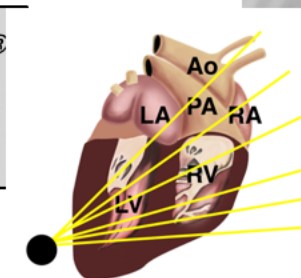

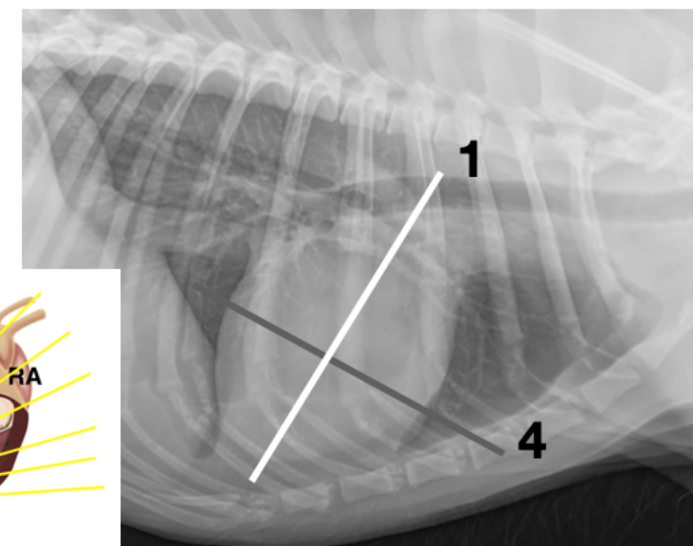

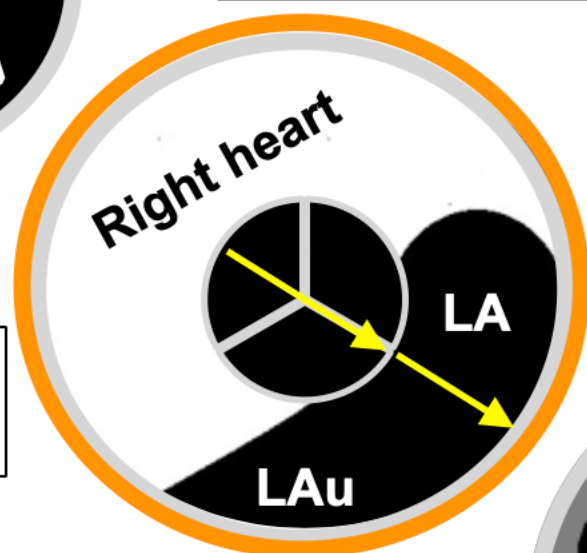

EPIC Guidelines
Swedish Method
LA:Ao

Mercedes Benz Sign



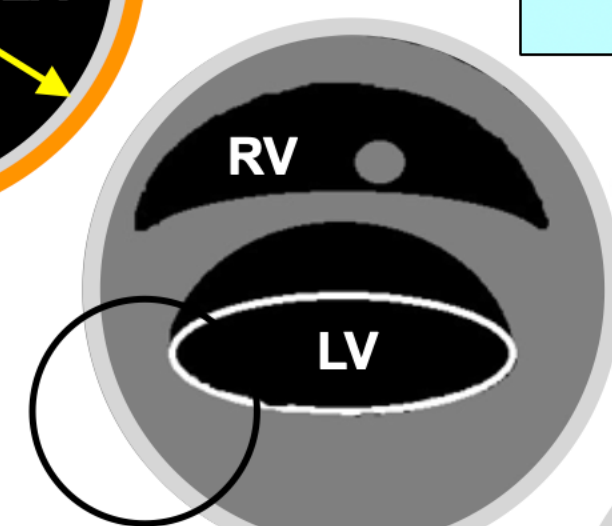

Fishmouth View

R/O Pulmonary Hypertension
PA:Ao > 1:1
RV:LV > 1:2
Flattened IVS on "Mushroom View"
FAT Caudal Vena Cava

Rotate 90 degrees



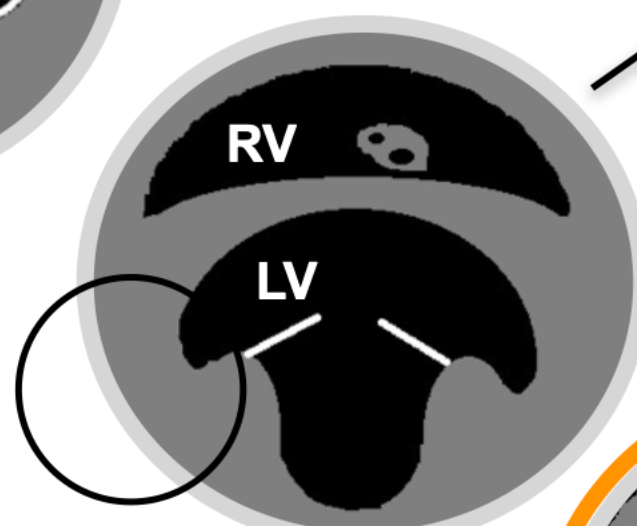

Windshield Wipers



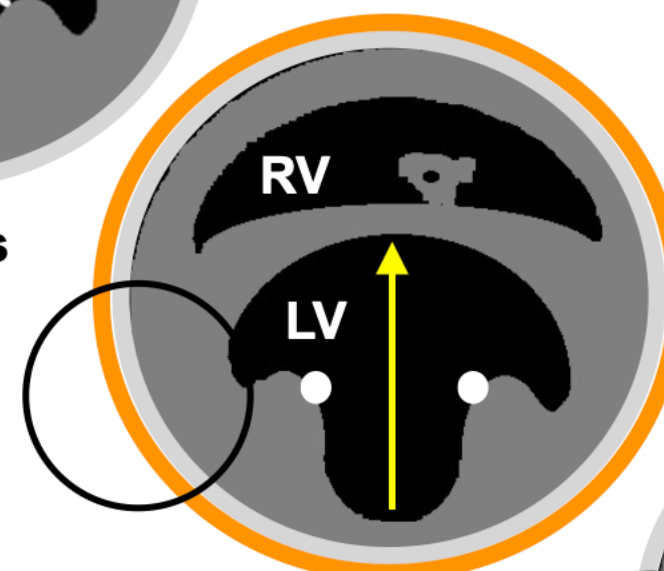

Mushroom View

EPIC Guidelines
LVIDdN Measurement

Long-axis 4-chamber View



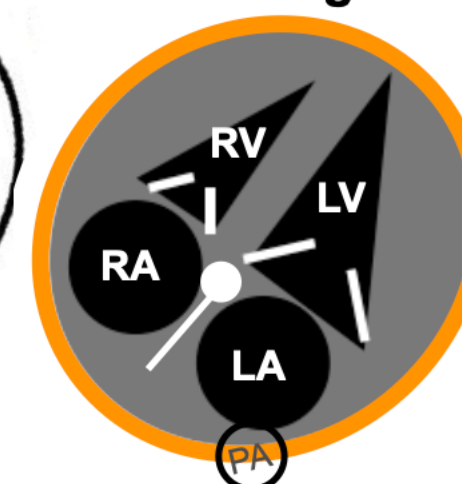

"Cranial Opens to
LVOT and Aorta
Caudal Closes to the
"White Dot" of
The 4-Chamber
View"
- Lisciandro GR

Normal Dog & Cat Long-axis 4-chamber View
RV 25-33% Size of LV
RA:LA 1:1
*Obvious Abnormal RV $\geq 50\%$ of LV

Right Heart Non-echo
Fallback
Caudal Vena Cava
"flat", "Bounce", "FAT"
Non-FAT CVC
Rules Out Right-sided
Congestive Heart Failure



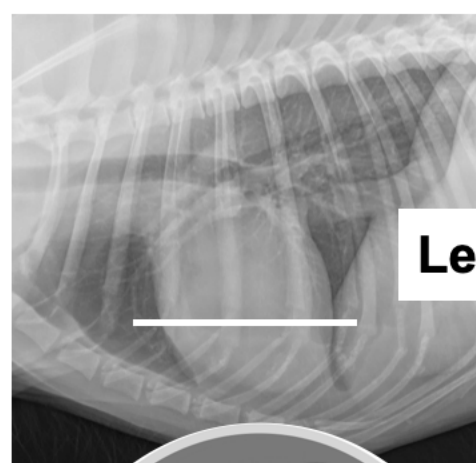

Left Short-axis View



Hammerhead Used for
Pericardial Effusion (PCE)



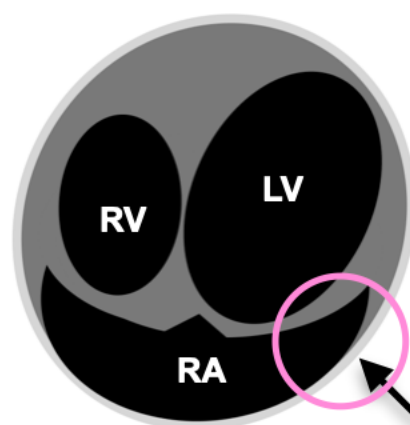

Smiley Face Used for
Hemangiosarcoma (HSA)



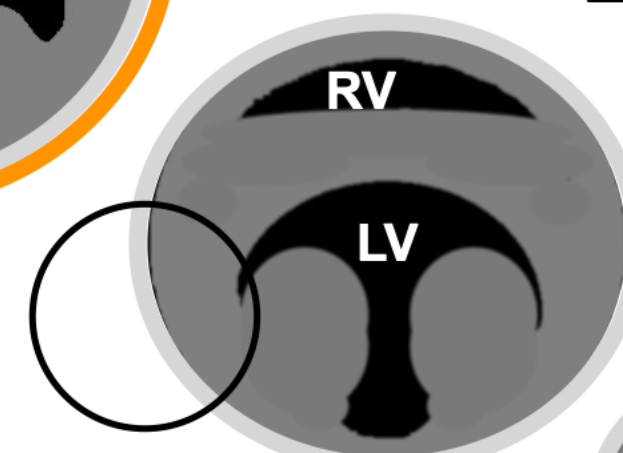

Batman Sign



Bull's Eye

Apex

With Permission Dr. Gregory Lisciandro, DVM,
Hill Country Veterinary Specialists and FASTVet.com © 2014, 2020, 2024