



## Gallbladder Wall Edema

Look Past the Diaphragm  
for PCE

## Racetrack Sign

Yes PCE

No PCE

Cardiac Gallbladder



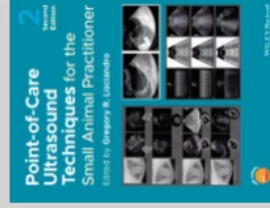

Look at the Caudal Vena Cava  
& TFAST® Echo Views

FAT CVC

Flat CVC

Bounce CVC

Look at TFAST Echo Views  
R/O DCM, PHT  
Cardiac Gallbladder

R/O Anaphylaxis  
Anaphylactic Gallbladder



Indeterminate

Do Global FAST® - Consider Patient Profile